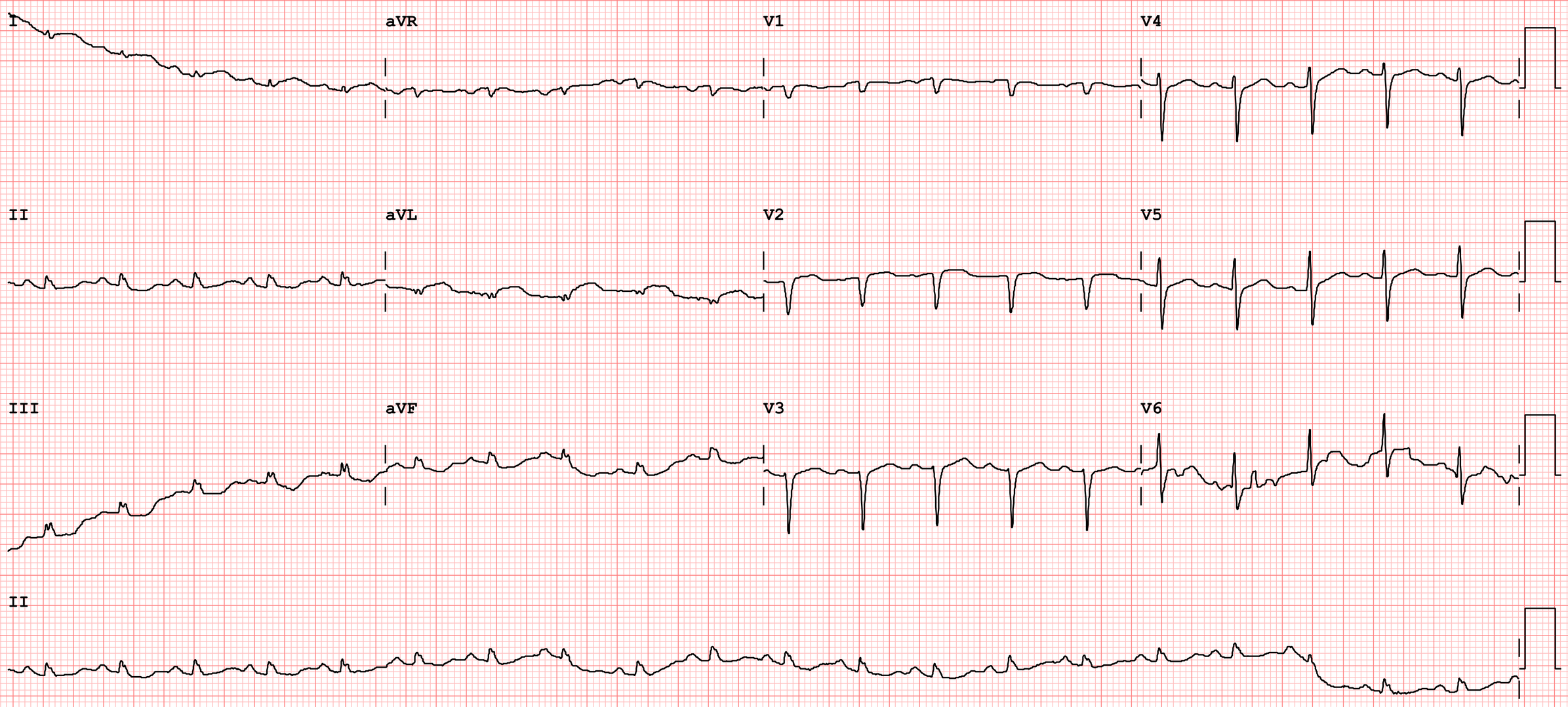
PULUMATI CHENDIKAMBA 23/06/2022 12:24:23

93 Years Female SRINIVASA HEART CENTRE,HNK,WGL.

Rate	122	. SINUS TACHYCARDIA.....rate> 99
RR	492	. LOW VOLTAGE, EXTREMITY LEADS.....all extremity leads <0.5mV
PR	145	. PROBABLE ANTEROSEPTAL INFARCT, OLD.....Q >30mS & abn ST-T, V1-V2
QRSD	85	. NONSPECIFIC REPOL ABNORMALITY, INFERIOR LEADS.....ST dep, T neg, II III aVF
QT	300	. MINIMAL ST ELEVATION, LATERAL LEADS.....ST >0.06mV, I aVL V5 V6
QTcB	428	. BASELINE WANDER IN LEAD(S) I,III,aVR,aVL
QTcF	380	
--AXIS--		
P	57	
QRS	81	
T	-42	

- ABNORMAL ECG -

12 Lead; Standard Placement Unconfirmed Diagnosis



Device: Speed: 25 mm/sec Limb: 10 mm/mV Chest: 10.0 mm/mV F 60~ 0.15-150 Hz 100B CL P?